- Miller NR. Paraneoplastic syndromes. In: Miller NR, ed. Walsh and Hoyt's clinical neuro-ophthalmology. 4th ed. Baltimore: Williams & Wilkins, 1988:1710-1746.
- Ahmed MN, Carpenter S. Autonomic neuropathy and carcinoma of the lung. Can Med Assoc J 1975;113:410-412.
- Lhermitte F, Gray F, Lyon-Caen O, Pertuiset BF, Bernard P. Paralysis of digestive tract with lesions of myenteric plexuses: a new paraneoplastic syndrome. Rev Neurol (Paris) 1980;136: 825-836.
- Schuffler MD, Baird HW, Fleming CR, et al. Intestinal pseudo-obstruction as the presenting manifestation of small cell carcinoma of the lung: a paraneoplastic neuropathy of the gastrointestinal tract. Ann Intern Med 1983;98:129-134.
 Chinn JS, Schuffler MD. Paraneoplastic visceral neuropathy
- Chinn JS, Schuffler MD. Paraneoplastic visceral neuropathy as a cause of severe gastrointestinal motor dysfunction. Gastroenterology 1988;95:1279-1286.
- 35. Condom E, Vidal A, Rota R, Graus F, Dalmau J, Ferrer I. Paraneoplastic intestinal pseudo-obstruction associated with high titres of Hu autoantibodies. Virchows Archiv A, Pathol Anat Histopathol 1993;423:507-511.

- 36. Moll JW, Henzen-Logmans SC, Van der Meche FG, Vecht CH. Early diagnosis and intravenous immune globulin therapy in paraneoplastic cerebellar degeneration. J Neurol Neurosurg Psychiatry 1993;56:112. Letter.
- Counsell CE, McLeod M, Grant R. Reversal of subacute paraneoplastic cerebellar syndrome with intravenous immunoglobulin. Neurology 1994;44:1184-1185.
- Graus F, Vega F, Delattre JY, et al. Plasmapheresis and antineoplastic treatment in CNS paraneoplastic syndromes with antineuronal antibodies. Neurology 1992;42:536-540.
- Lennon VA. Calcium channel and related paraneoplastic disease autoantibodies. In: Peter JB, Shoenfeld Y, eds. Autoantibodies. The Netherlands: Elsevier Science B.V., 1996:139-147.
- 40. Vernino S, Adamski J, Lennon VA. Neuronal nicotinic acetylcholine receptor autoantibodies in patients with subacute autonomic neuropathy, Isaacs' syndrome, or small cell carcinoma-related paraneoplastic disorders. Neurology 1998; in press. Abstract.

Progressive ventral posterior cortical degeneration presenting as alexia for music and words

David Q. Beversdorf, MD; and Kenneth M. Heilman, MD

Article abstract—Patients with posterior cortical atrophy may have dorsal visual system (occipital-parietal) dysfunction (optic ataxia, visuospatial disorientation, and simultanagnosia), ventral visual system (occipital-temporal) dysfunction (pure alexia, prosopagnosia, visual anomia, and agnosia), or both. We report a professional musician with ventral system dysfunction whose first symptom was alexia for music. Subsequently, she developed pure alexia for words but had preserved sorting of words. These observations suggest that the ventral visual system is important in music and word reading. However, sorting of words may be mediated by the dorsal visual system.

In 1988, Benson et al.¹ described five patients with a progressive dementia who had alexia, agraphia, visual agnosia, and components of Balint's, Gerstmann's, and transcortical sensory aphasia syndromes. The term posterior cortical atrophy was used to describe this syndrome because of the prominent posterior atrophy seen on imaging studies in some patients.

Since this report, patients have been described that initially have optic ataxia, visuospatial disorientation, and simultanagnosia.^{2.3} Other cases have initially had spelling or letter-by-letter alexia (pure alexia) and visual anomia.⁴ As a result, Mackenzie Ross et al.³ and Caselli⁵ proposed a division of these posterior cortical atrophy cases into dorsal ("where" visual system) and ventral ("what" visual system) subtypes. Pathology on such cases is generally regarded to be that of Alzheimer's disease.^{3,5} We report a professional musician with the ventral subtype of posterior cortical degeneration whose first symptom was an inability to read music. In addition, although she had a spelling alexia, she could sort words by categories.

Case report. A 65-year-old woman who is a professional musician was evaluated at the Memory Disorders Clinic at the University of Florida College of Medicine. Five to 6 years prior, she noticed difficulty sight-reading new music. Subsequently, she began to have more frequent lapses in memory while performing at concerts. However, her memory for music when not having to perform before audiences was relatively preserved. She then developed difficulty

From the Department of Neurology, University of Florida College of Medicine, and the Neurology Service, Department of Veterans Affairs Medical Center, Gainesville, FL.

Supported by the Medical Research Service of the Department of Veterans Affairs.

Received March 24, 1997. Accepted in final form April 25, 1997.

Address correspondence and reprint requests to Dr. Kenneth M. Heilman, Box 100236, University of Florida, Gainesville, FL 32610-0236.

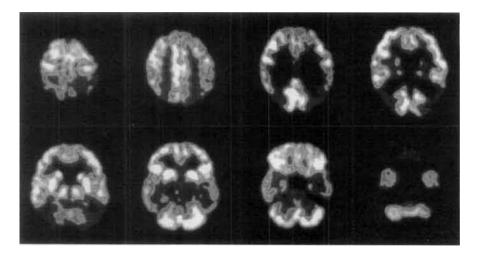

Figure. 18-Fluorodeoxyglucose PET axial images for this patient. Top left images are superior, bottom right images are inferior (every third image is shown). Images are reversed (left side of brain is on the right side of each image).

reading text, but writing was preserved. Eventually, she was unable to read her own writing after being distracted. Although formal ophthalmologic evaluation was normal, there were inconsistent reports of a right homonymous field defect. Over the period of 5 to 6 years, her symptoms slowly and steadily progressed to include difficulties with word finding and recent memory. Past medical history was significant for treated hypertension and hypothyroidism. She was also receiving postmenopausal estrogen replacement therapy.

Her general physical examination was unremarkable. Her neurologic examination revealed inconsistent extinction to double simultaneous visual and auditory stimuli (finger rustle) on the right side and bilateral extensor plantar responses without other pyramidal signs.

Although the patient's spontaneous speech was not anomic, she performed the Boston Naming Test⁶ poorly, obtaining a score of 20. The patient made primarily visual perceptual (agnosic) errors. The patient also had a mild amnesia (Hopkins Verbal Learning Test⁷ Form 1 score of 16) and an impaired ability to copy intersecting pentagons. Although the patient made some mild apraxic errors with her left hand, her finger naming and right-left orientation, comprehension, repetition, and verbal fluency were all normal. Her frontal subcortical functioning was also normal. There was no distractability on visual field testing, no impersistence to eye closure, and no errors on contrasting programs. She had a normal 1-minute word fluency score with the letters FAS (35) and no Parkinson's signs.

Supplementary testing revealed that she had poor recognition of famous faces. Although the patient's writing was normal, her reading was abnormal. She was only able to read the most simple words and used a letter-by-letter strategy. The patient was rapidly presented with cards (approximately one per second) that had words printed on them. The words were presented too quickly to use this letter-by-letter strategy. The patient correctly sorted these words into living or nonliving categories in seven of seven trials. She did not have optic ataxia (an impairment in visually guided movement) or color anomia.

No abnormalities were observed on her MRI, but PET revealed posterior cortical hypometabolism, sparing the calcarine cortex, that was more prominent on the left than on the right (figure). Discussion. Based on studies of nonhuman primates, Ungerleider and Mishkin⁸ divided the visual stream into a dorsal "where" and a ventral "what" system. Humans with bilateral dorsal occipitalparietal lesions demonstrate simultanagnosia, optic ataxia, and psychic paralysis of gaze (Balint's syndrome) and elements of Gerstmann's syndrome (agraphia, acalculia, right-left confusion, and finger agnosia) and aphasia. Our patient showed none of these signs. In contrast, patients with ventral occipital-temporal lesions demonstrate alexia without agraphia with letter-by-letter reading, visual object agnosia, and prosopagnosia. Our patient showed all these signs. Based on the preservation of functions mediated by the dorsal visual stream and the malfunction of the functions mediated by the ventral visual stream, our patient appeared to have primarily a ventral posterior cortical degeneration.³

Whereas alexia for music has not been reported with degenerative diseases, it has been reported to be associated with alexia for words in patients with strokes, including alexia without agraphia.⁹ Since the work of Dejerine, alexia without agraphia has been associated with ventral temporal-occipital lesions. However, using PET, Sergent et al.¹⁰ studied music reading in normal subjects and found activation in the dorsal (occipital-parietal) visual stream. These PET findings appear to be inconsistent with the observations that difficulty with reading music has been associated with alexia without agraphia from stroke and hence ventral visual stream dysfunction.¹¹ When performing PET studies to localize functions, investigators often use subtraction techniques. The comparison task used by Sergent et al.¹⁰ was having their subjects view dots. Perhaps the visual presentation of dots activated ventral structures sufficiently to obscure the ventral activation induced by reading music. It is possible that reading music requires activation of both the dorsal and ventral visual streams. Whereas written music contains spatial arrays that denote pitch, it also contains symbols that denote elements such as timing, clefs, sharps, and flats. Perhaps the spatial elements are

processed by the dorsal visual stream and the nonspatial elements are processed by the ventral visual stream. Partial support for this postulate comes from the observations of Judd et al.,¹¹ who reported a composer with pure alexia (alexia without agraphia with letter-by-letter reading) who had trouble reading unfamiliar music but appeared to read pitch better by looking at the relation of each note to its predecessor. Unfortunately, we did not have an opportunity to learn which elements of music reading were defective in our patient, but future studies may be directed at investigating this dissociation.

Coslett and Saffran¹² reported a patient with pure alexia from a left ventral occipital-temporal lesion. They asked their patient to sort words he could not read into edible and nonedible or animal and nonanimal categories. Because this patient with a left hemispheric lesion was able to sort words that he was unable to read, Coslett and Saffran¹² suggested that the ability to sort may be mediated by the patient's preserved right hemisphere. Our patient had behavioral (e.g., prosopagnosia) evidence for bilateral ventral dysfunction. Therefore, it is possible that her preserved sorting may be mediated not by the right hemisphere but rather by the left hemisphere's dorsal visual system. The patient of Coslett and Saffran¹² also had a preserved left hemispheric dorsal visual system. Although functional preservation of the dorsal visual systems suggests that her preserved implicit word processing was mediated dorsally, our patient's PET images were not taken during the sorting procedure and do not help to resolve this issue. Furthermore, one must be cautious in drawing conclusions regarding brain localization from focal cortical degeneration syndromes due to

the presence of more widespread dysfunction in these syndromes than in focal lesions such as strokes. Therefore, further studies are needed to test the left dorsal versus the right hemisphere sorting hypotheses.

References

- 1. Benson DF, Davis RJ, Snyder BD. Posterior cortical atrophy. Arch Neurol 1988;45:789-793.
- Graff-Radford NR, Bolling JP, Earnest F, Shuster EA, Caselli RJ, Brazis PW. Simultanagnosia as the initial sign of degenerative dementia. Mayo Clin Proc 1993;68:955-964.
- Mackenzie Ross SJ, Graham N, Stuart-Green L, et al. Progressive biparietal atrophy: and atypical presentation of Alzheimer's disease. J Neurol Neurosurg Psychiatry 1996;61: 388-395.
- Freedman L, Selchen DH, Kaplan R, Garnett ES, Nahmias C. Posterior cortical dementia with alexia: neurobehavioural, MRI, and PET findings. J Neurol Neurosurg Psychiatry 1996; 61:388-395.
- 5. Caselli RJ. Focal and asymmetric cortical degeneration syndromes. The Neurologist 1995;1:1-19.
- Kaplan E, Goodglass H, Weintraub S, Segal O. Boston Naming Test. Philadelphia: Lea and Febiger, 1983.
- 7. Brandt J. The Hopkins verbal leaning test: development of a new memory test with six equivalent forms. Clin Neuropsychol 1991;5:125-142.
- Ungerleider LG, Mishkin M. Two cortical visual systems. In: Ingle DJ, Mansfield RJW, Goodale MA, eds. The analysis of visual behavior. New York: Academic Press, 1982:549-586.
- 9. Benson DF, Geschwind N. The alexias. In: Vinken PJ, Bruyn GW, eds. Handbook of clinical neurology, Vol. 4. Amsterdam: North-Holland, 1969:112-140.
- Sergent J, Zuck E, Terriah S, MacDonald B. Distributed neural network underlying musical sight-reading and keyboard performance. Science 1992;257:106-109.
- 11. Judd T, Gardner H, Geschwind N. Alexia without agraphia in a composer. Brain 1983;106:435-457.
- Coslett HB and Saffran EM. Optic aphasia and the right hemisphere: a replication and extension. Brain Lang 1992;43: 148-161.